Surface projections of the lobes and the fissures of the lungs



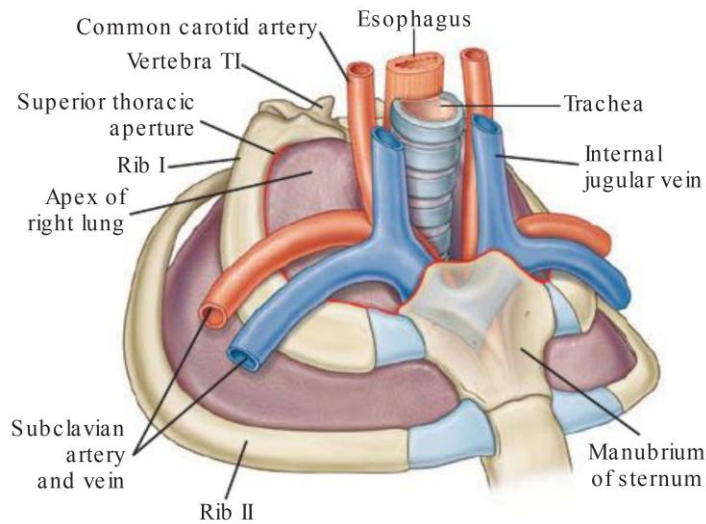

Superior thoracic aperture



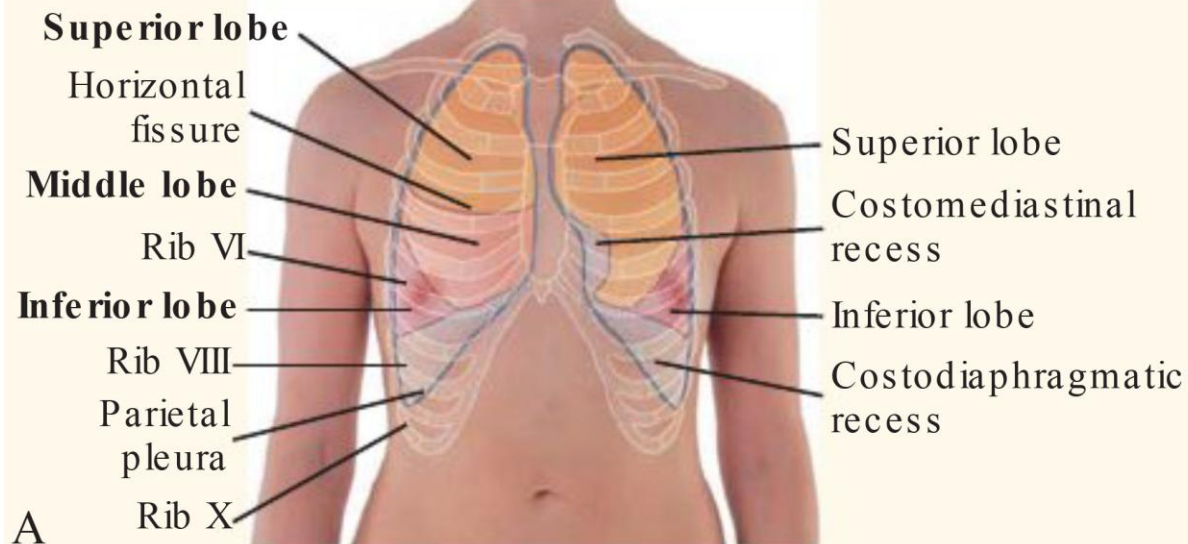

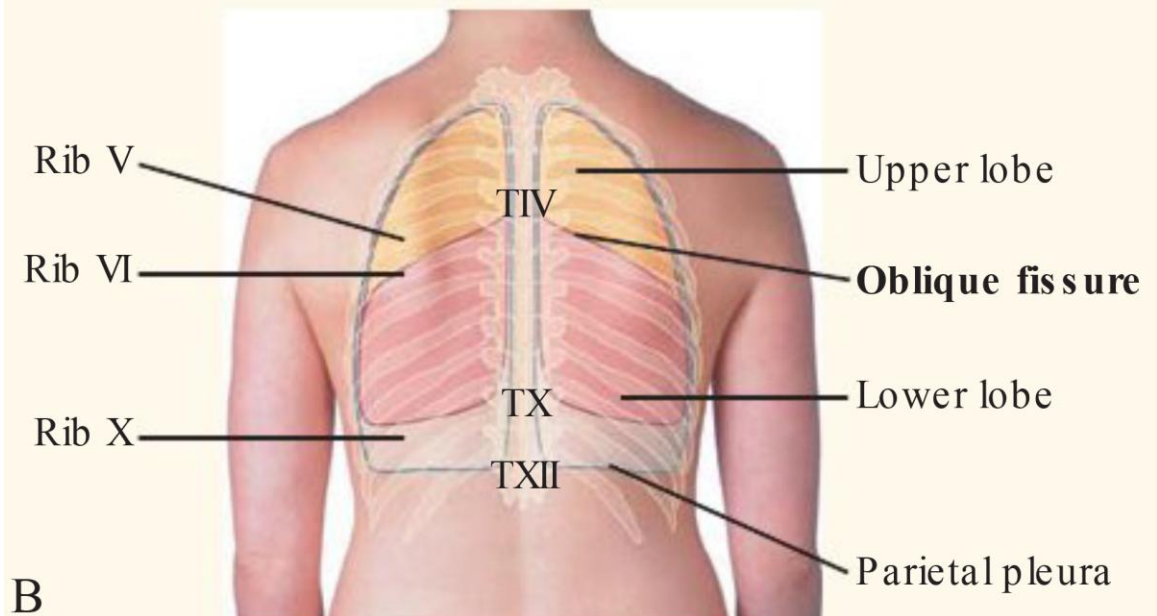

Pleura



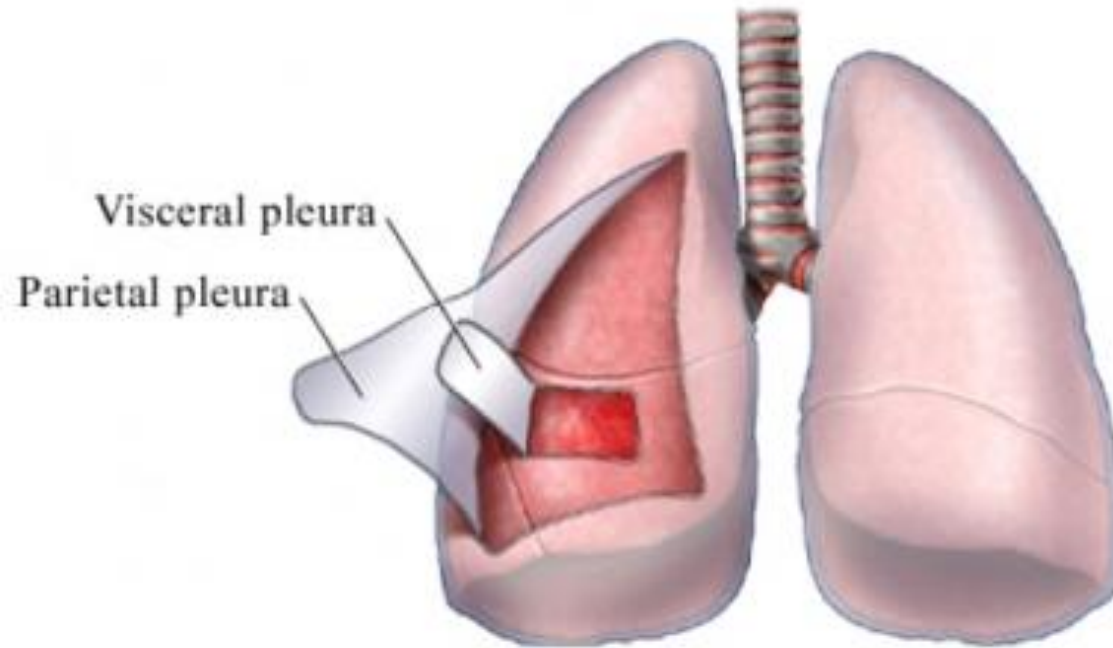

Source: <https://emedicodiary.com/que/49/mbbs-1st-year-notes-of-pleura>

parietal pleura:

- costal pleura
- mediastinal pleura
- diaphragmatic pleura
- cupula pleurae

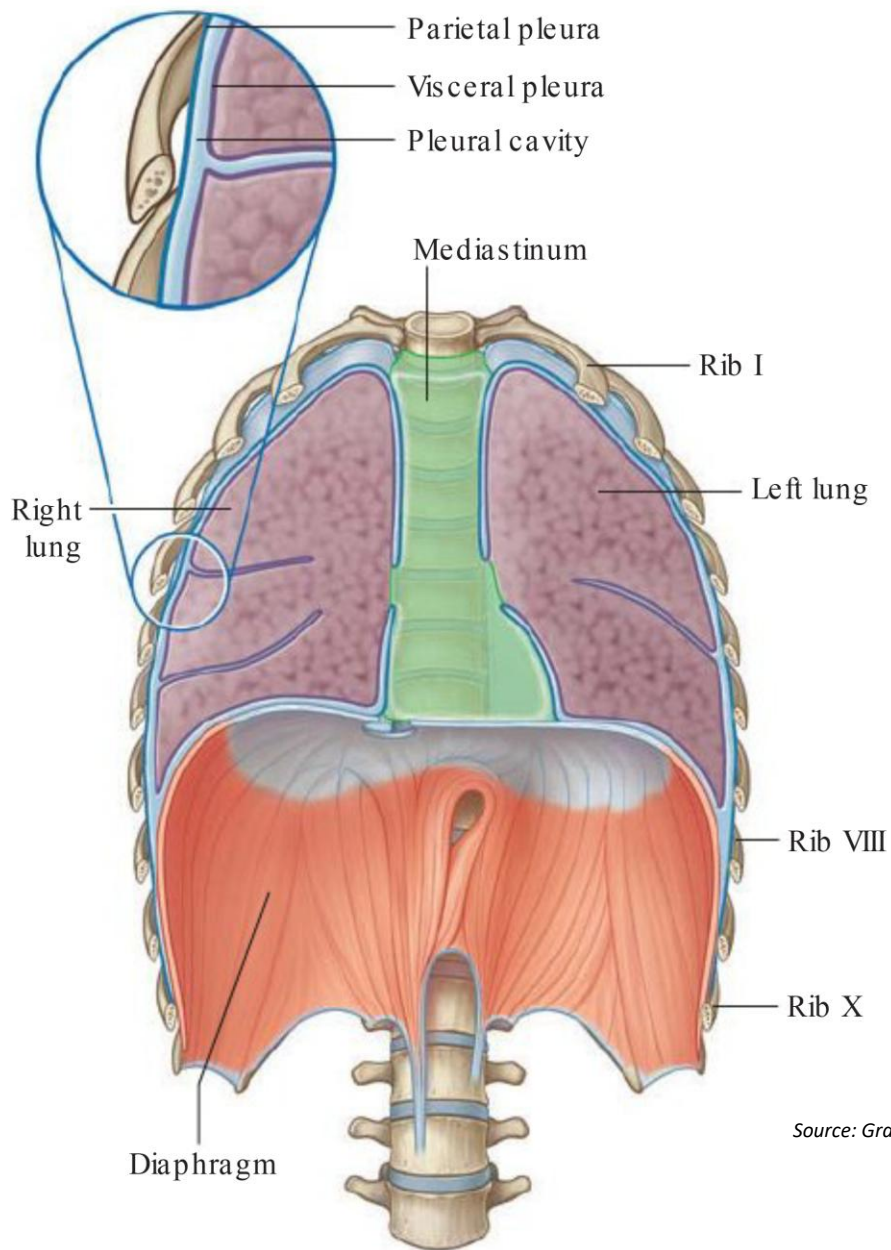

Pleural cavities



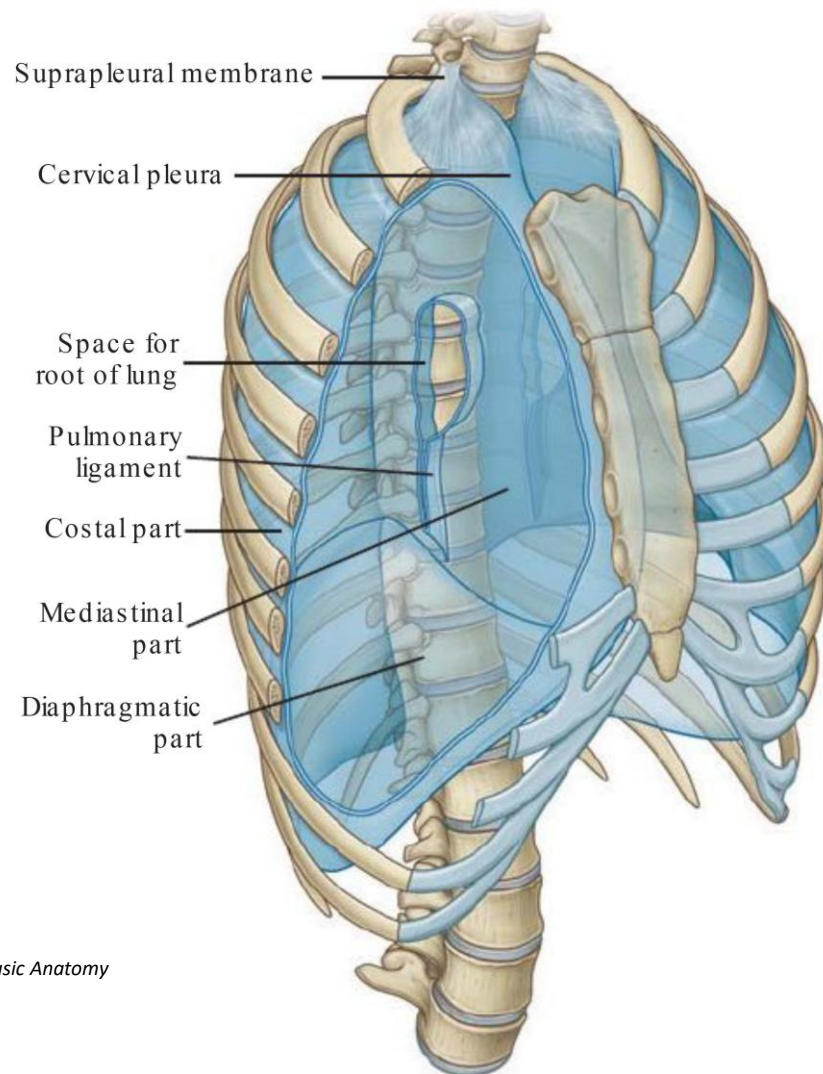

Parietal pleura

Source: Gray's Basic Anatomy



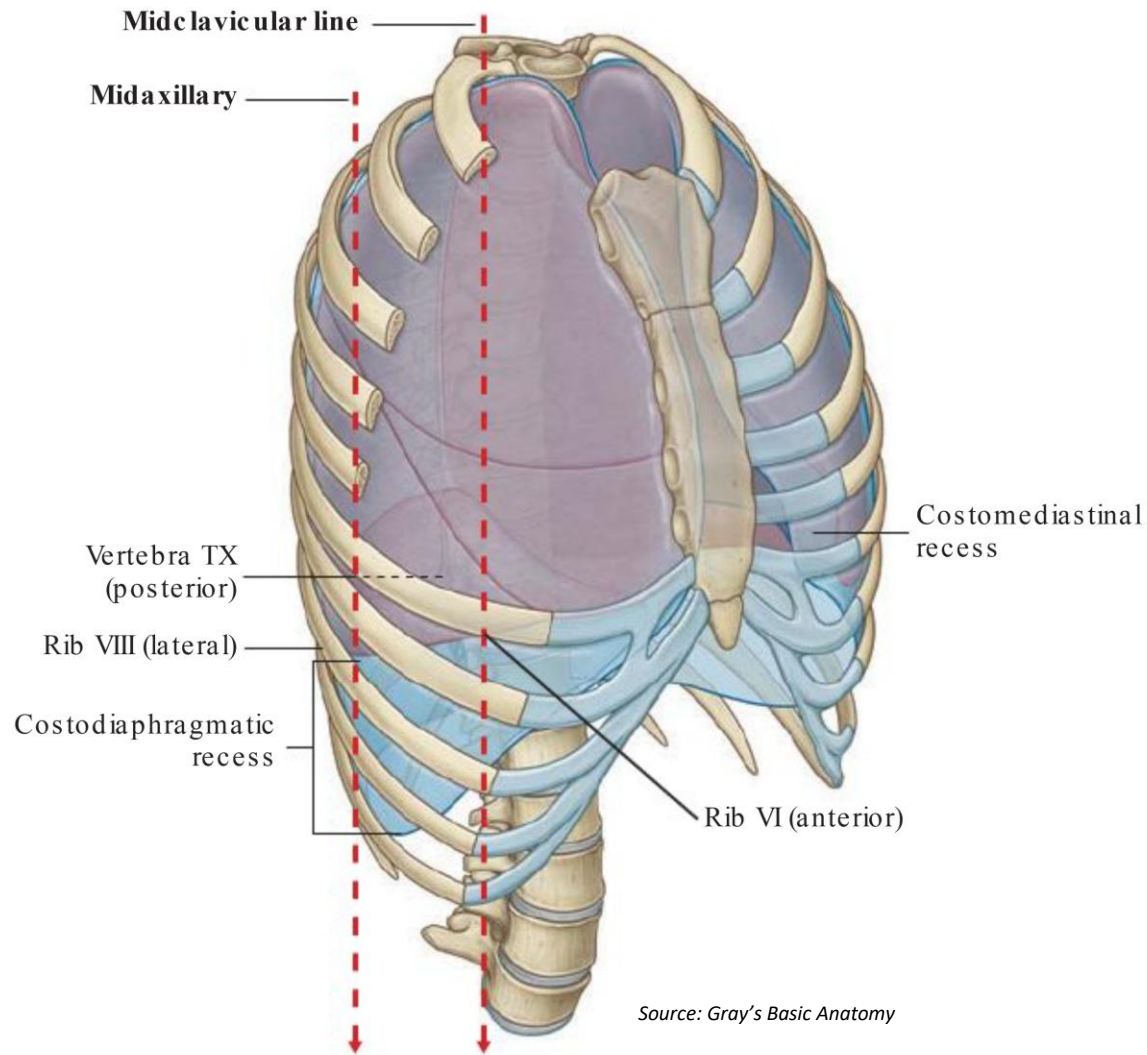

Parietal pleural reflections and recesses